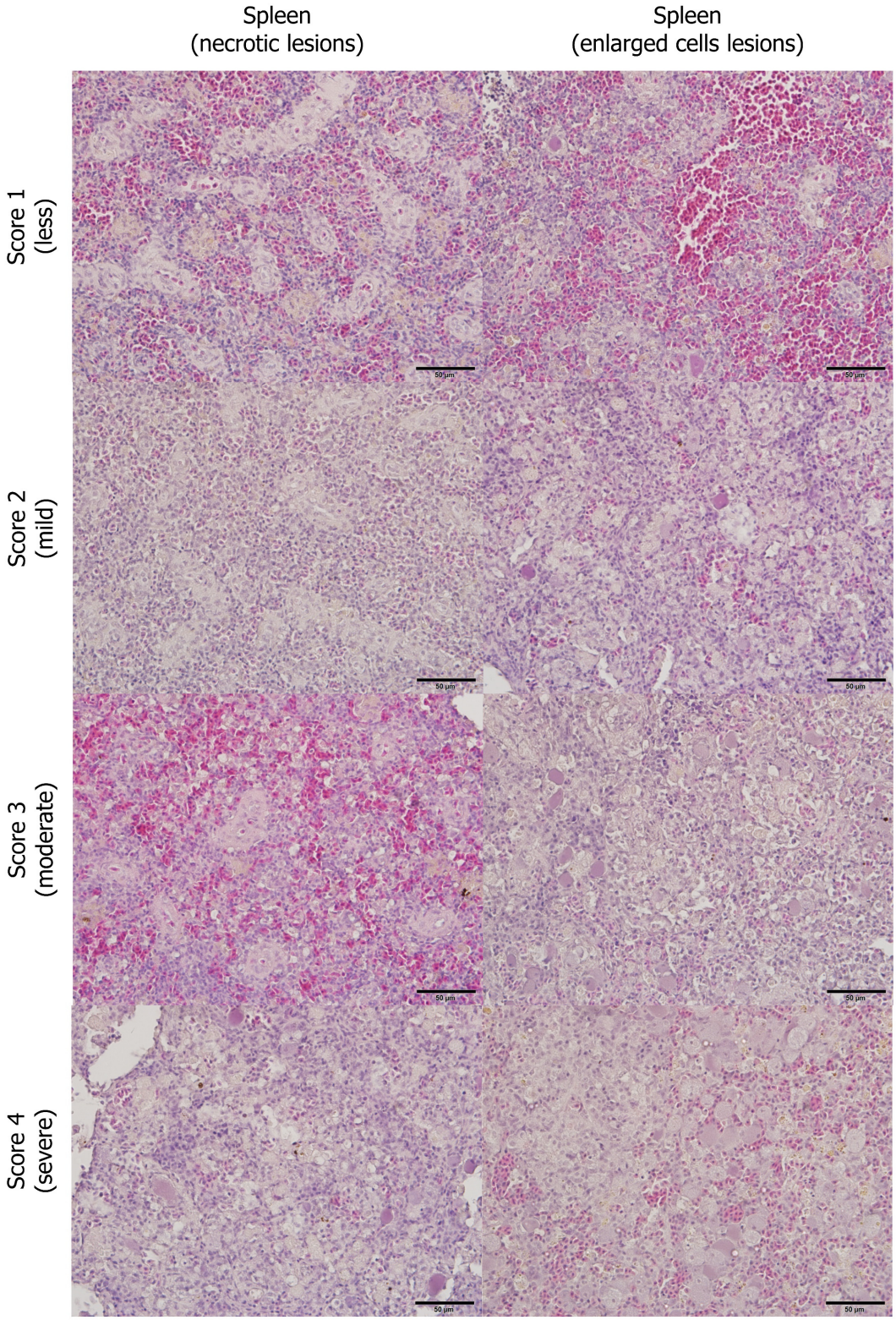
Supplementary material



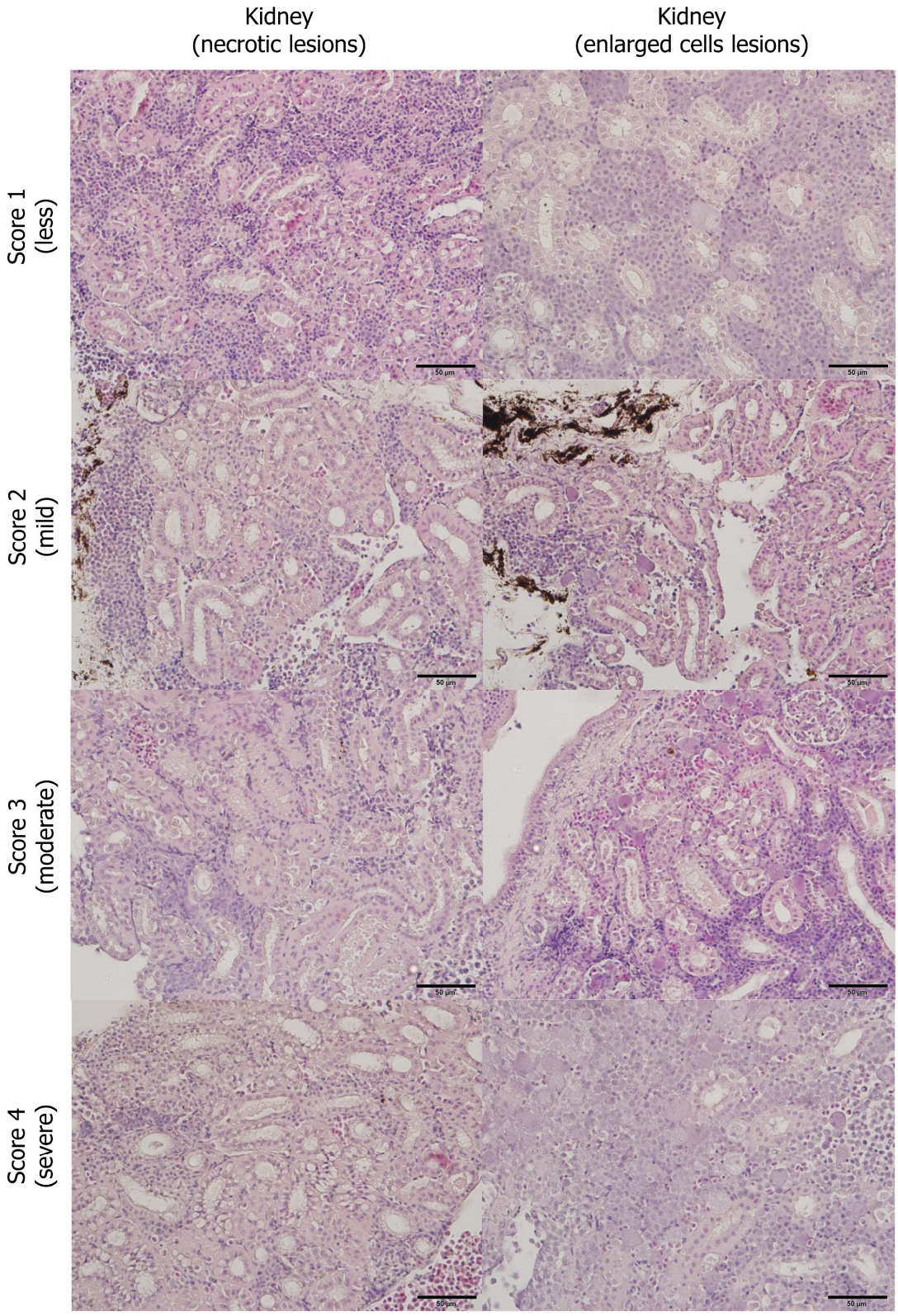

Kidney
(necrotic lesions)
Kidney
(enlarged cells lesions)
Score 1
(less)
Score 2
(mild)
Score 3
(moderate)
Score 4
(severe)
50 µm

Figure S1. Scoring of lesions: Histopathological scoring of the lesions of red sea bream iridovirus-induced necrotizing lesions and enlarged cells lesions in the rock bream (*Oplegnathus fasciatus*) spleen and kidney tissues (haematoxylin and eosin stain, bar = 50 μm).